

Fig. 1

Prefrontal Area



Fig. 2a

Frontal Lobe



Fig. 2b

Sensorimotor



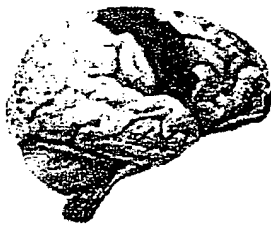

Fig. 2c

Parietal Lobe



Fig. 2d

Occipital Lobe

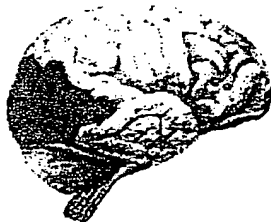

Fig. 2e

Temporal Lobe

Fig. 2f



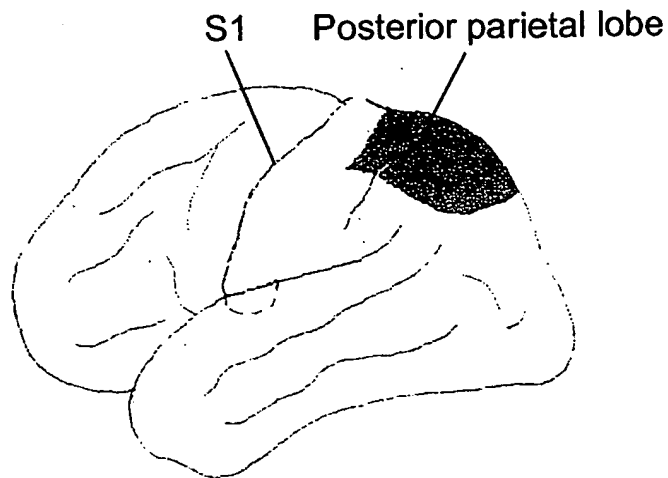

Origin of tract

Fig. 3a



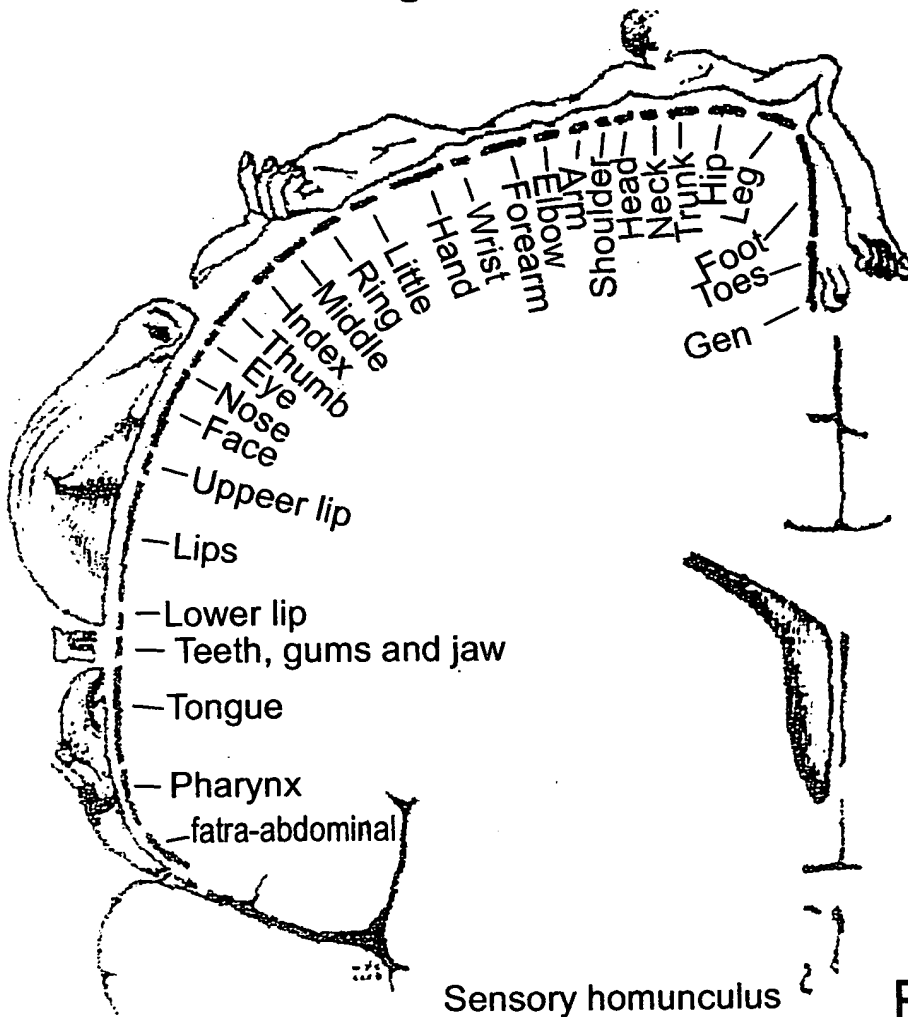

Sensory homunculus

Fig. 3b



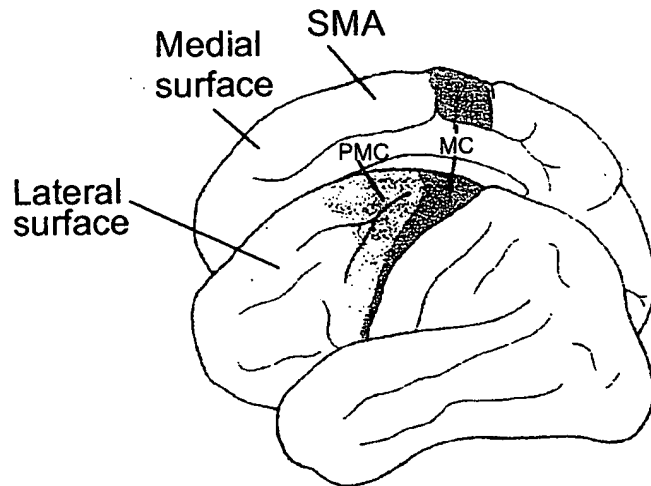

Origin of corticospinal tract

Fig. 4a



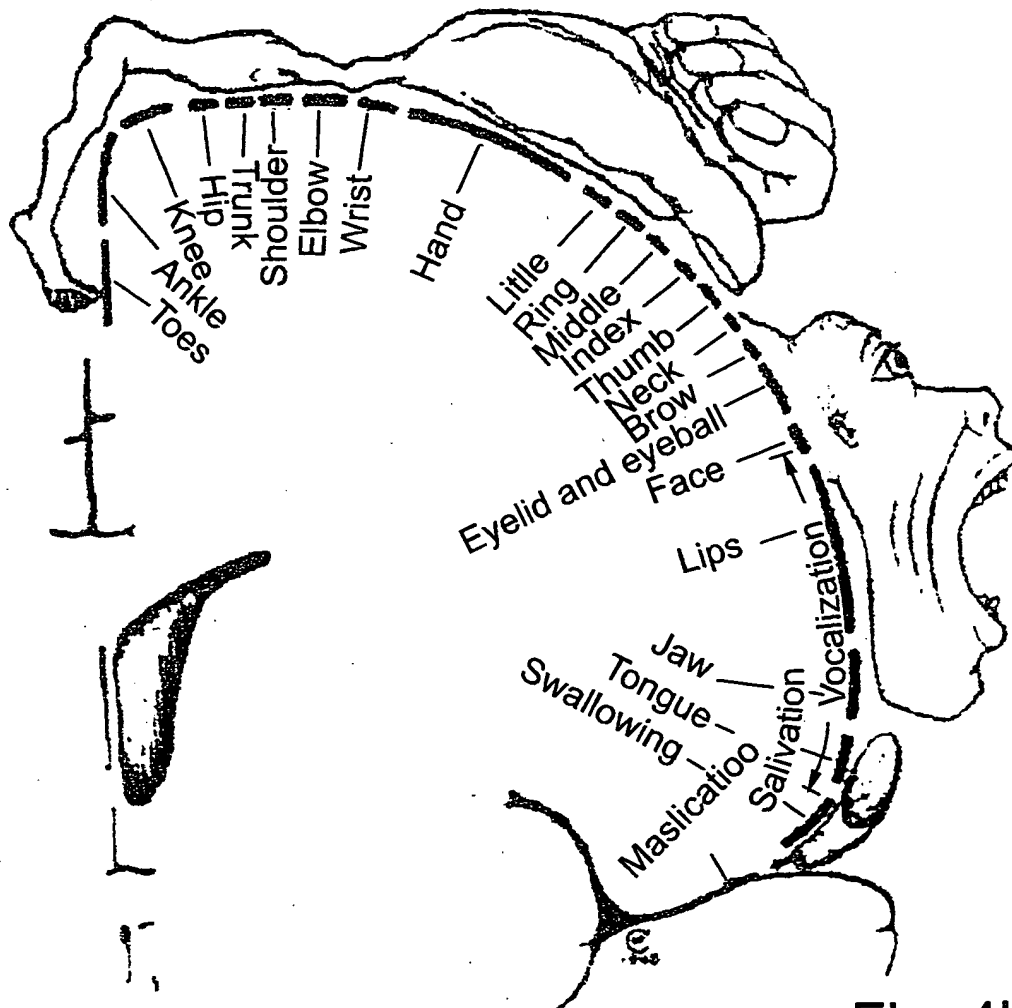

Motor homunculus

Fig. 4b

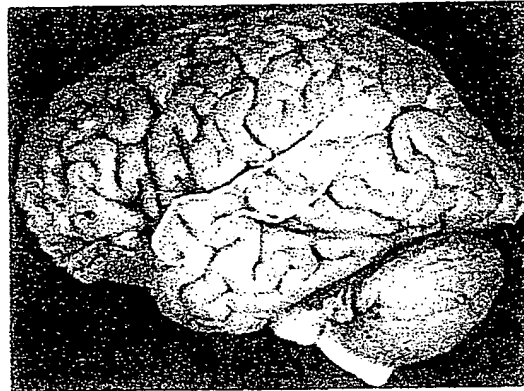

Fig. 5

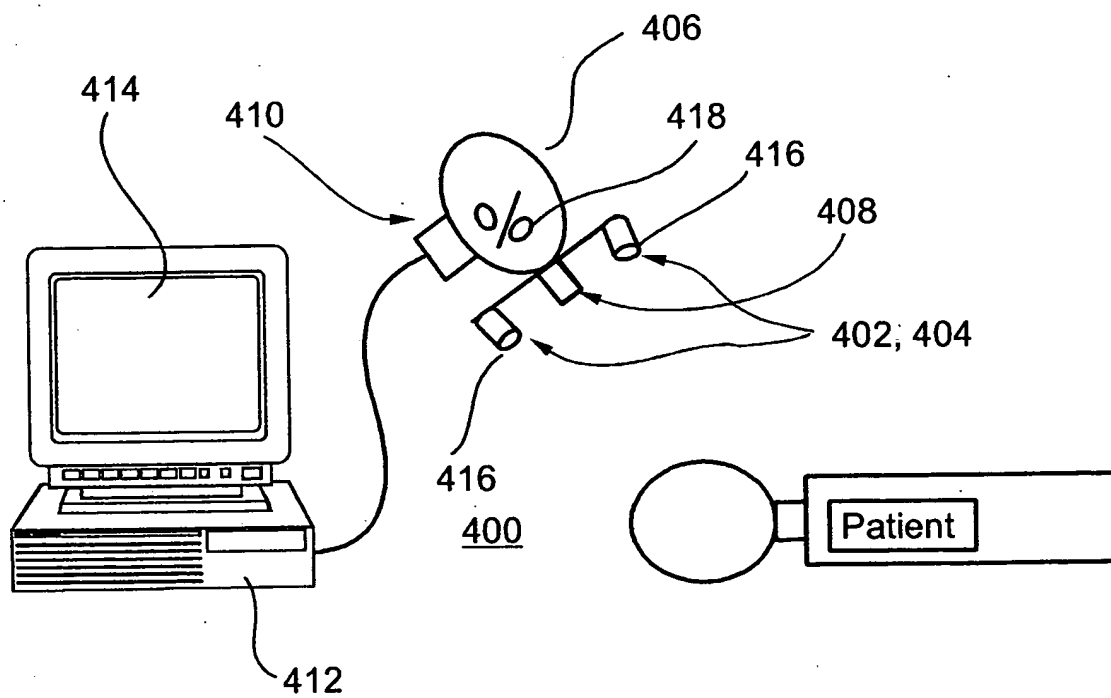

Fig. 6

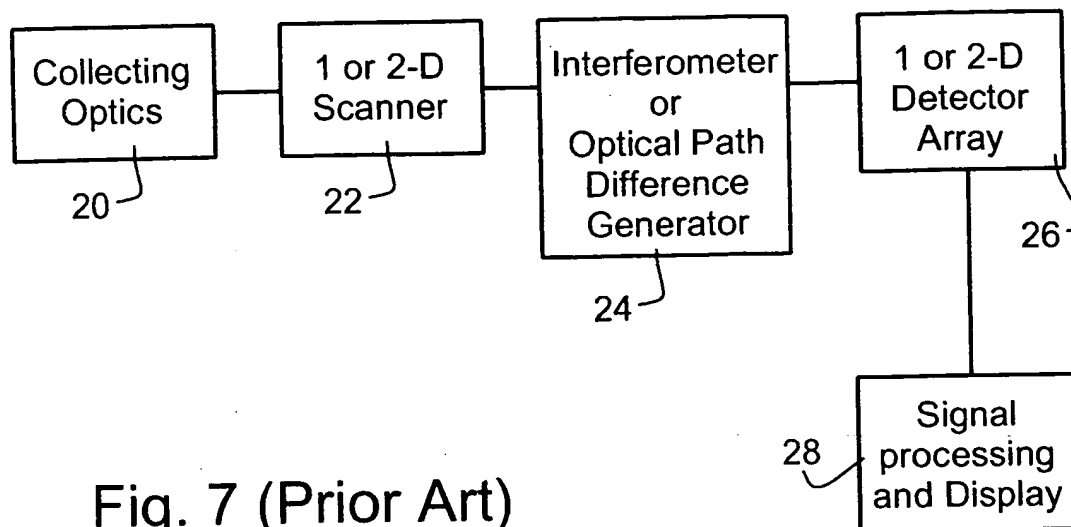

Fig. 7 (Prior Art)

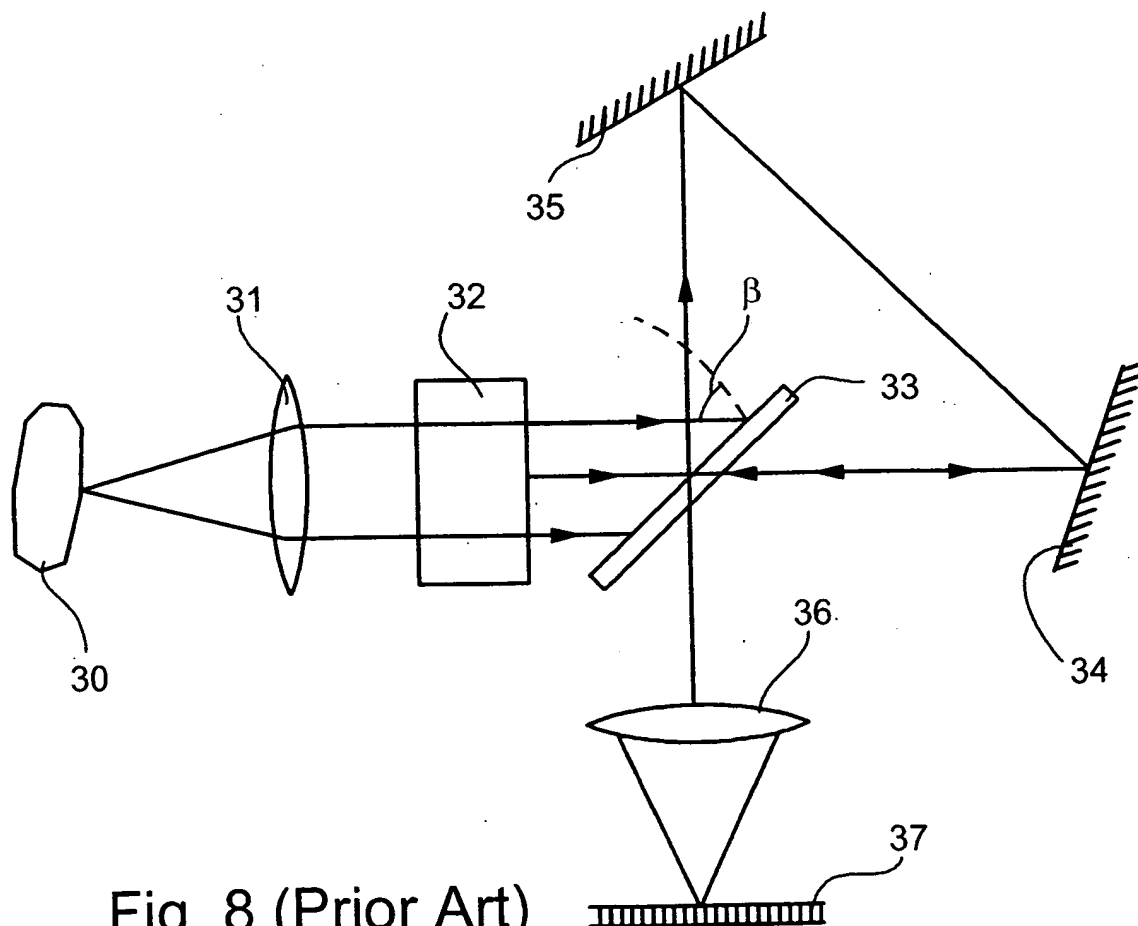

Fig. 8 (Prior Art)

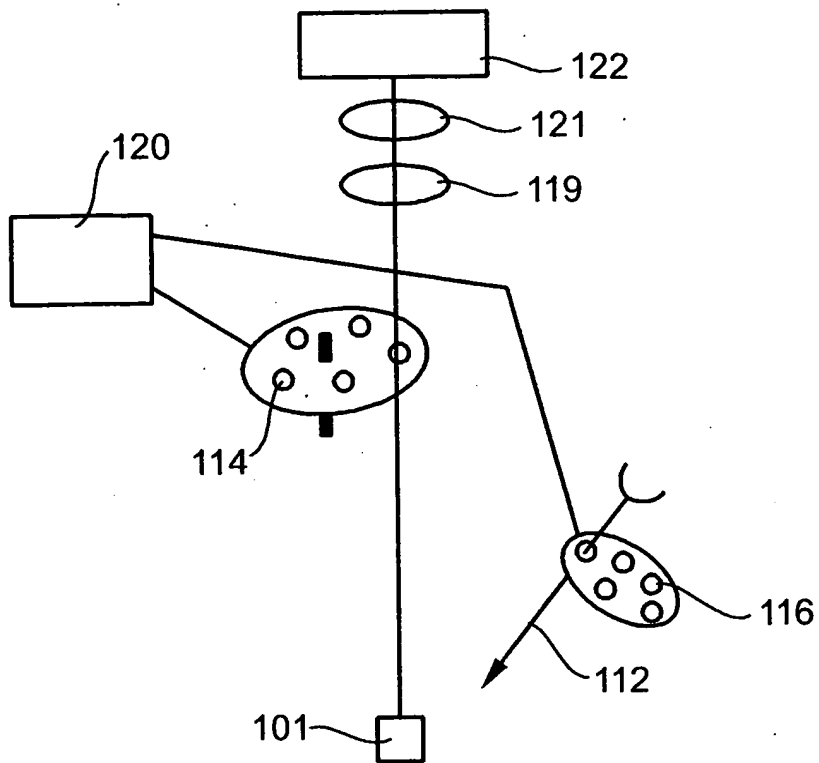

Fig. 9



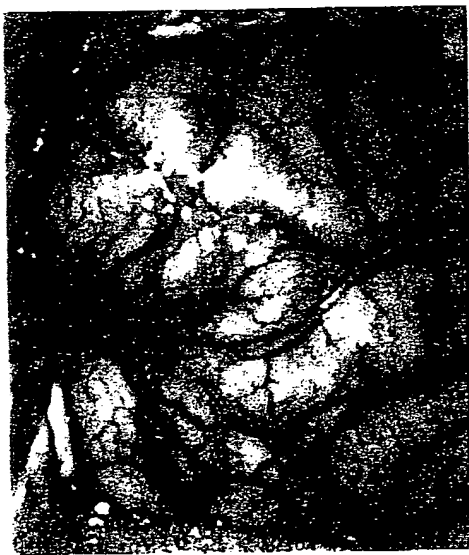

Fig. 10

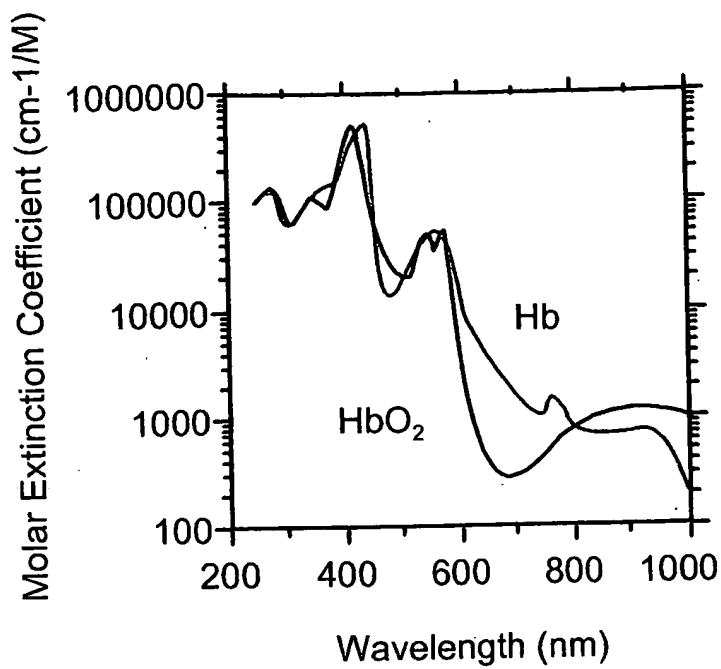

Fig. 11

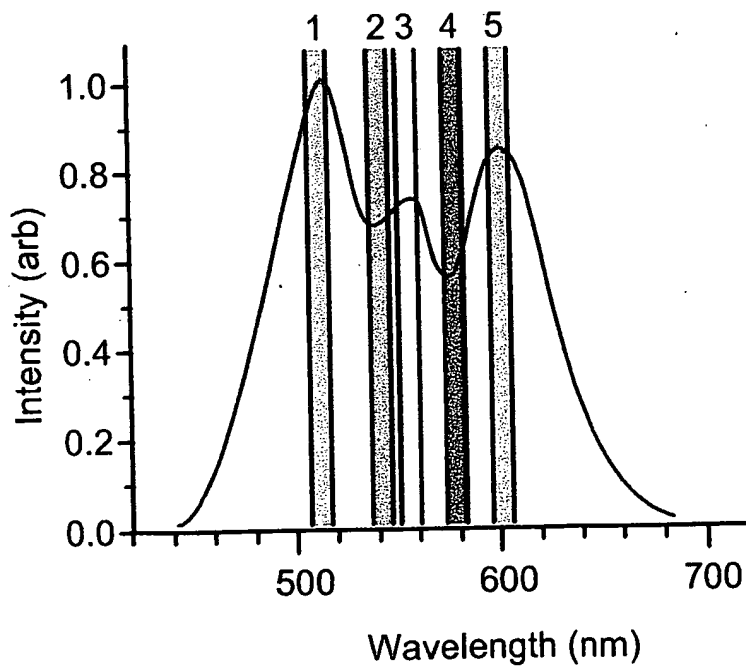

Fig. 12

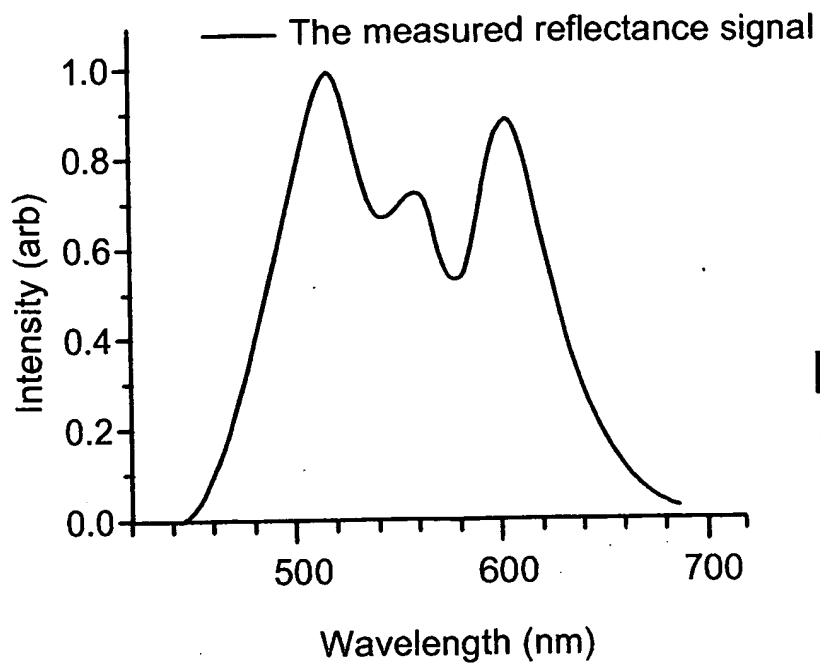

Fig. 13a

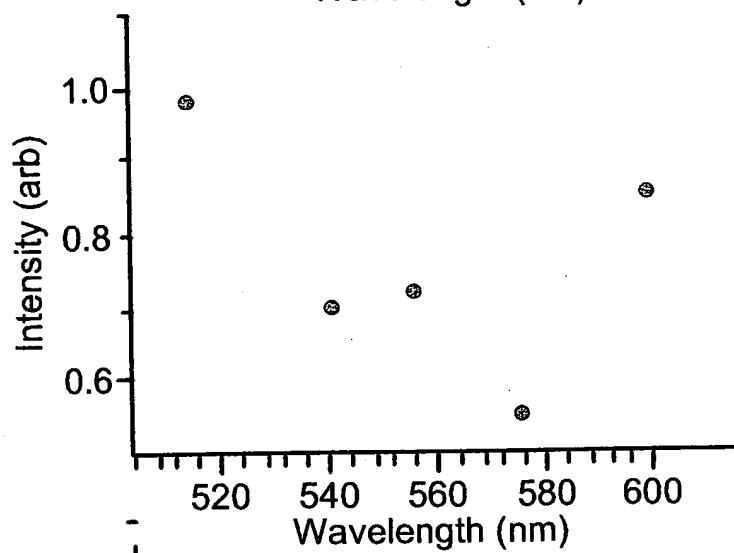

Fig. 13b

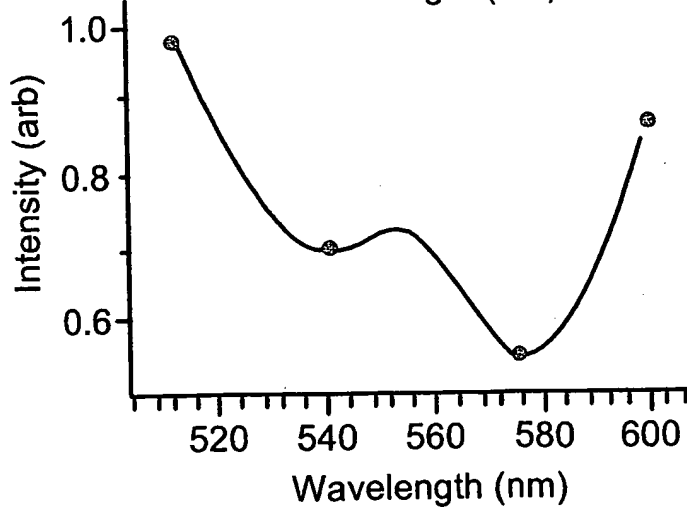

Fig. 13c

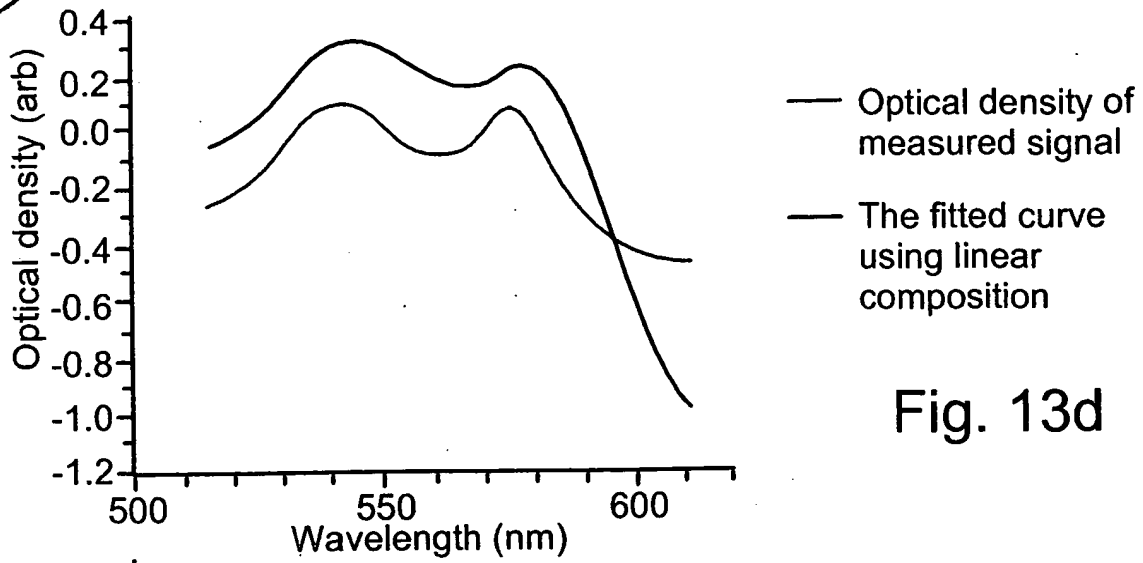

Fig. 13d

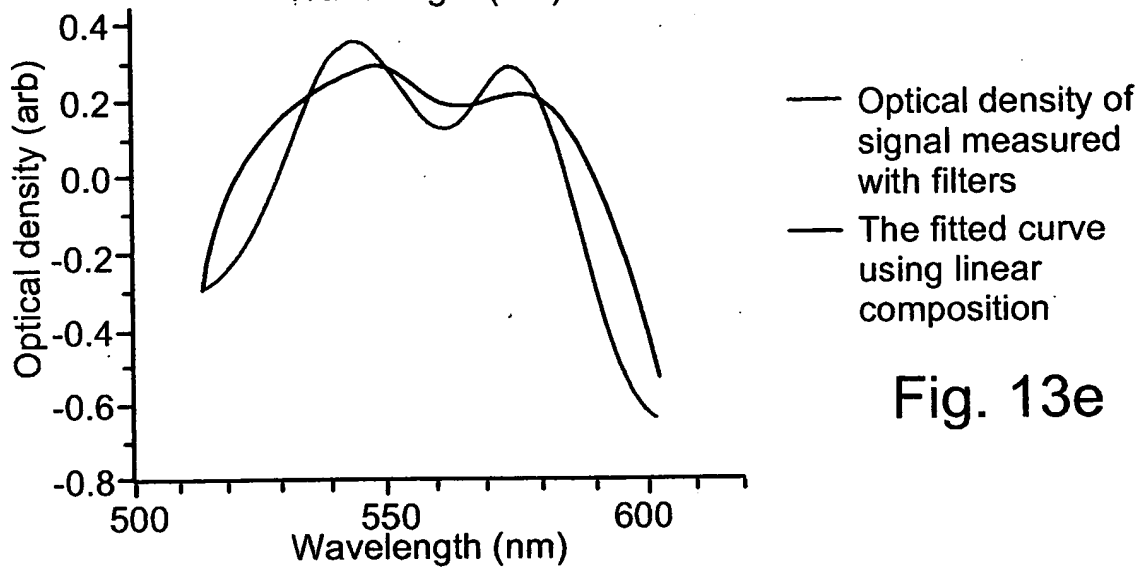

Fig. 13e

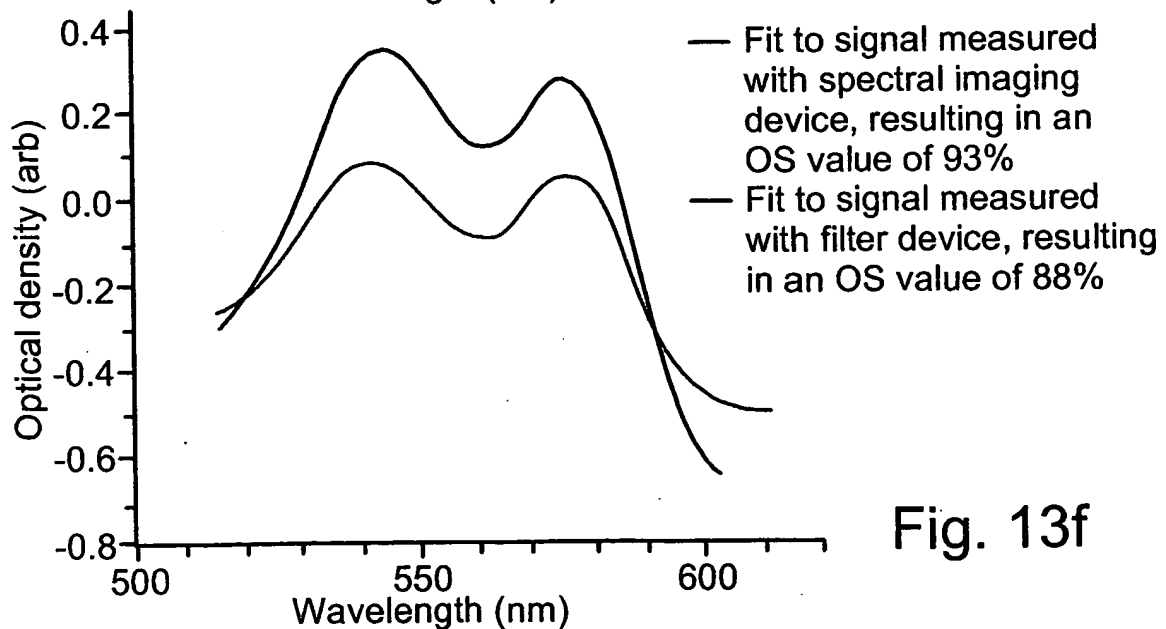

Fig. 13f

Fig. 14



Fig. 15



Fig. 16



Fig. 17



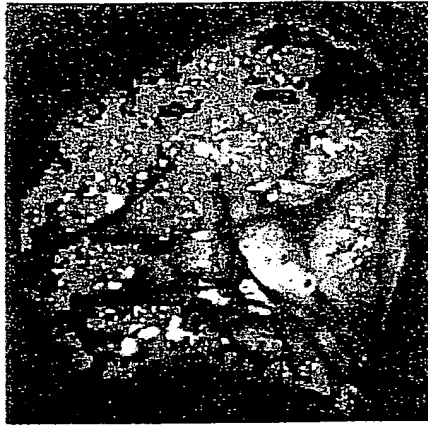

Fig. 18

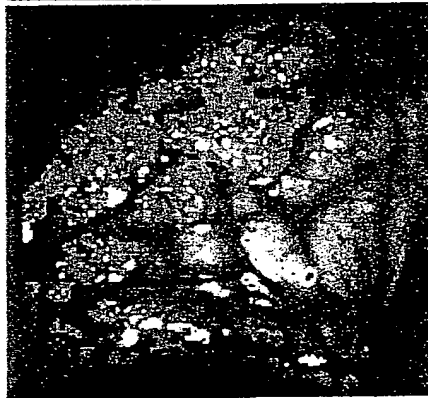

Fig. 19





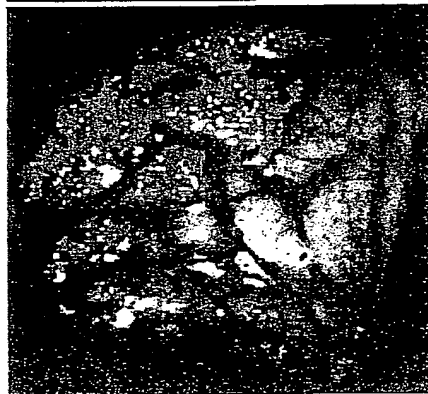

Fig. 20



Fig. 21



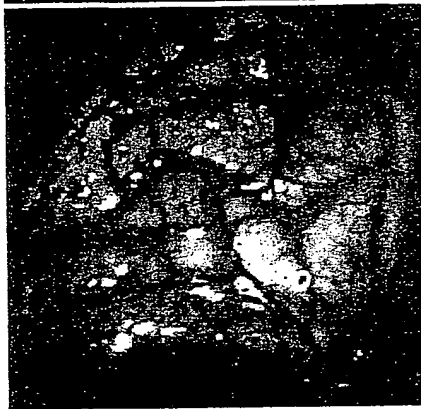

Fig. 22



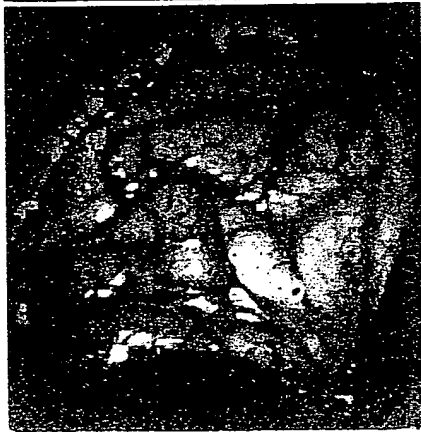

Fig. 23



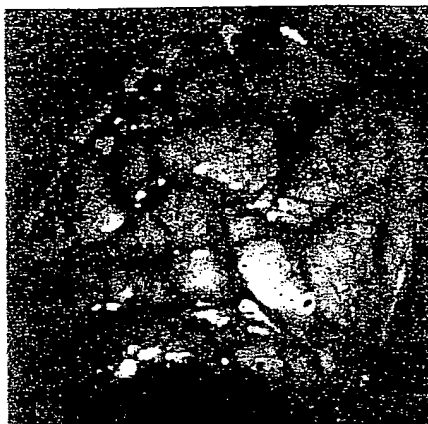

Fig. 24

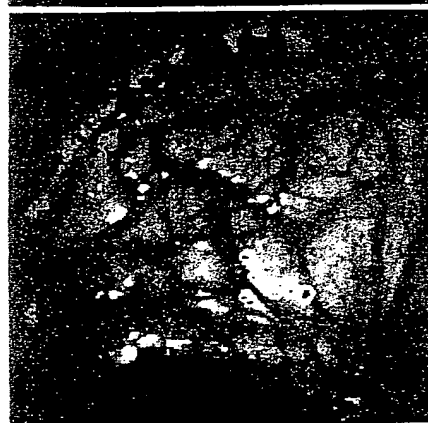

Fig. 25

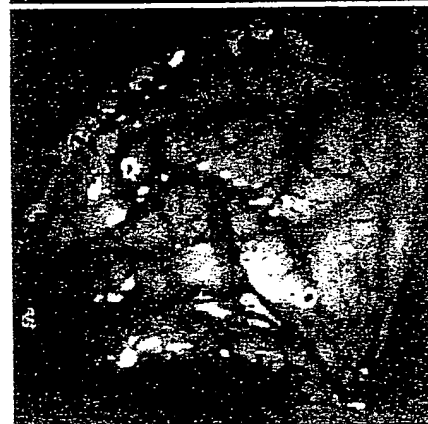

Fig. 26



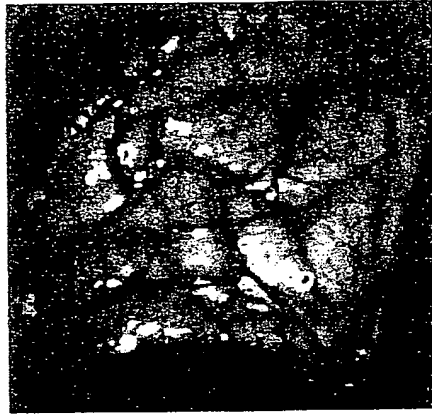

Fig. 27

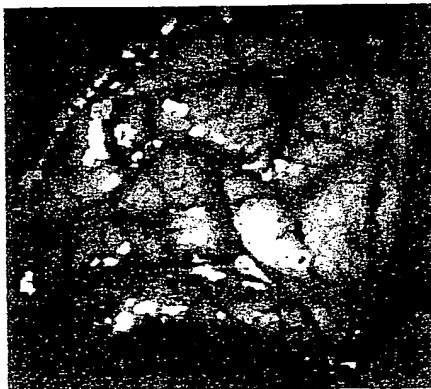

Fig. 28



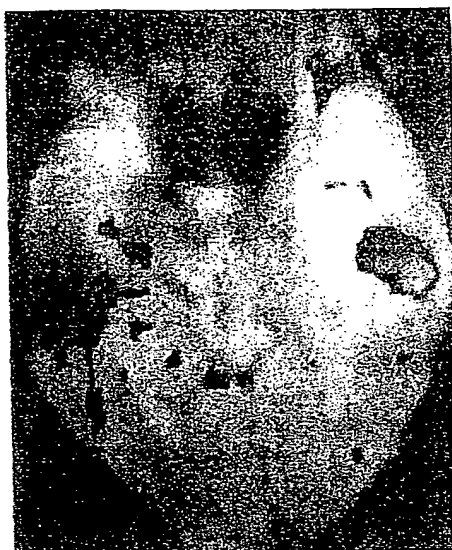

Fig. 29

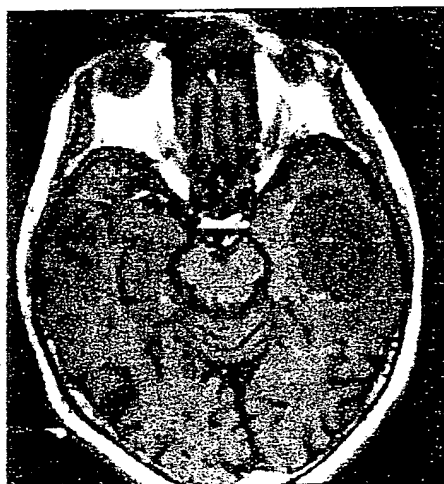

Fig. 30





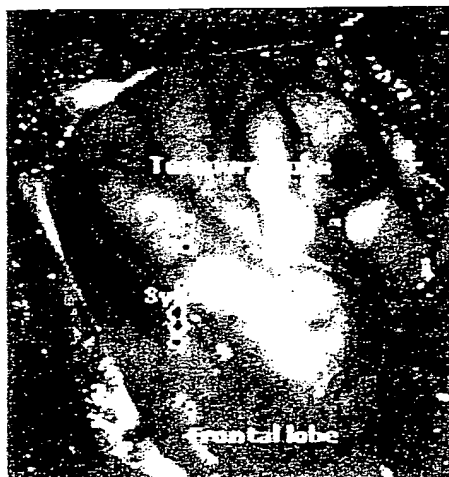

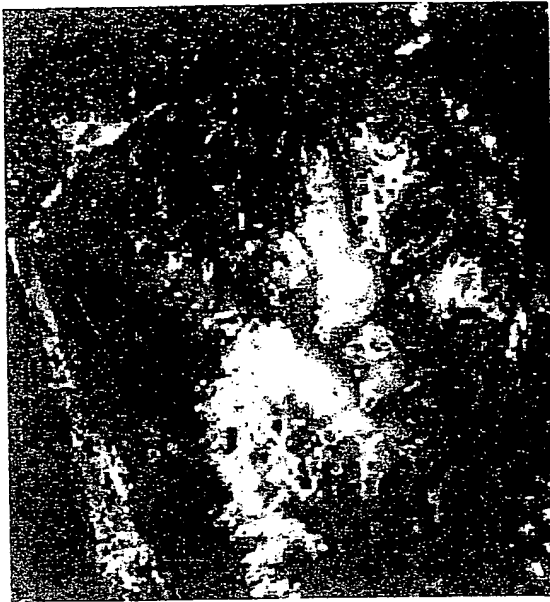

Fig. 31



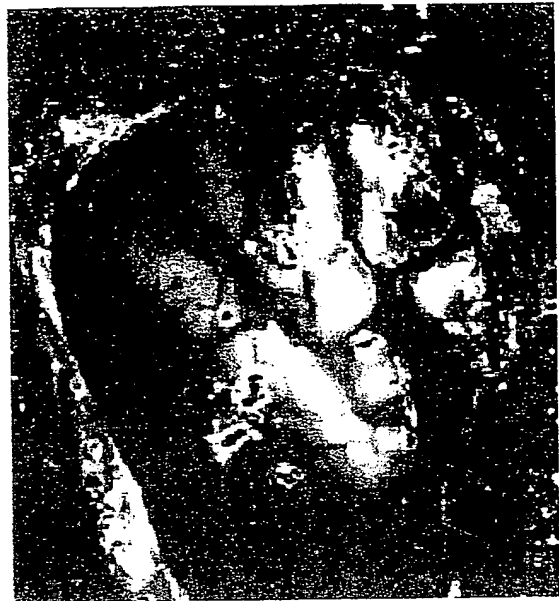

Fig. 32

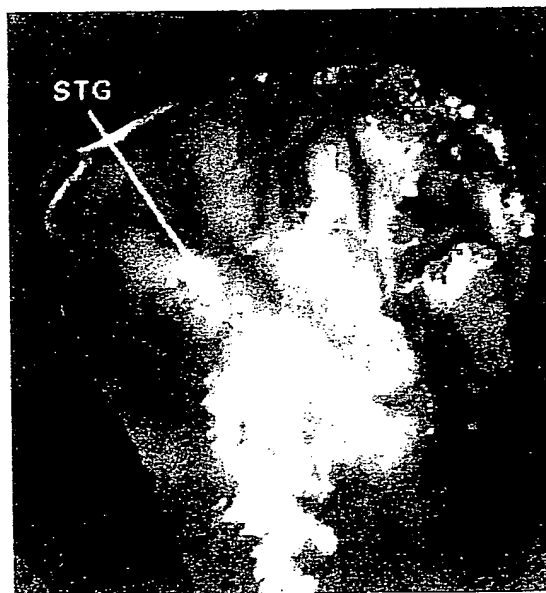

Fig. 33

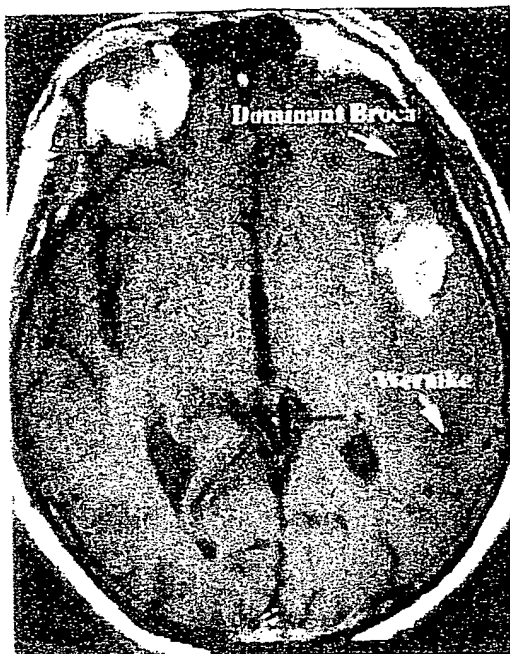

Fig. 34



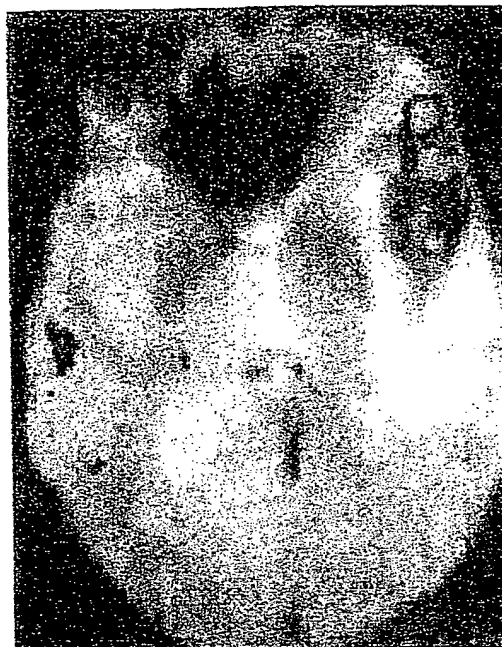

Fig. 35

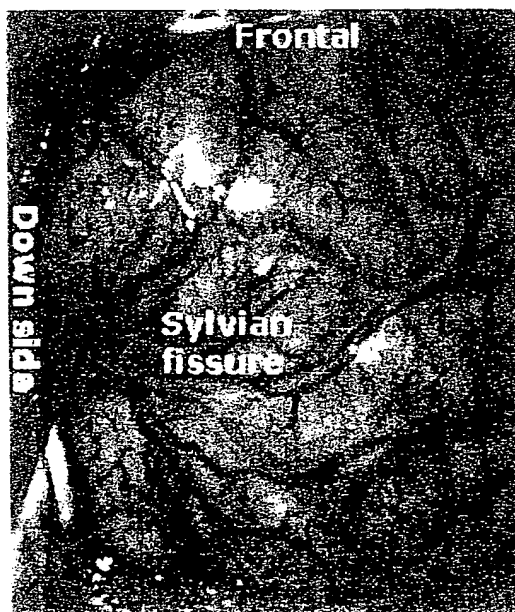

Fig. 36

Fig. 37



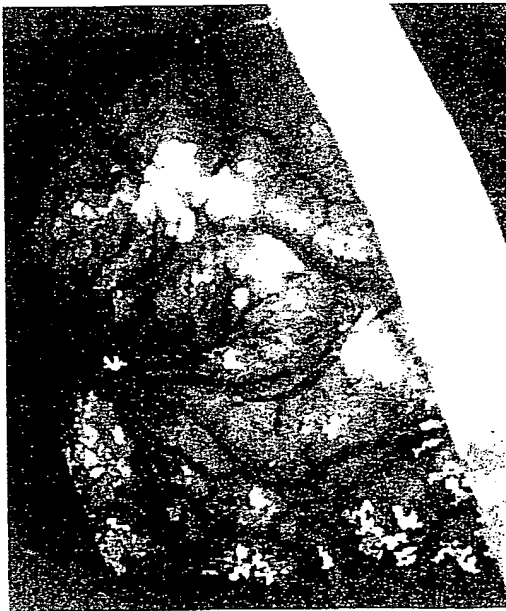

Fig. 38



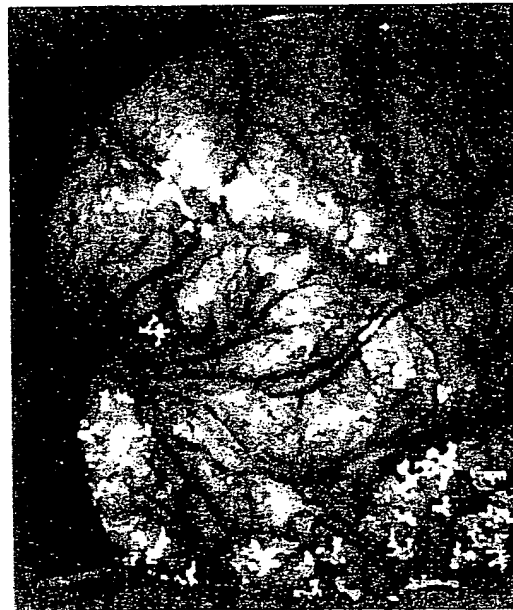

Fig. 39



Fig. 40



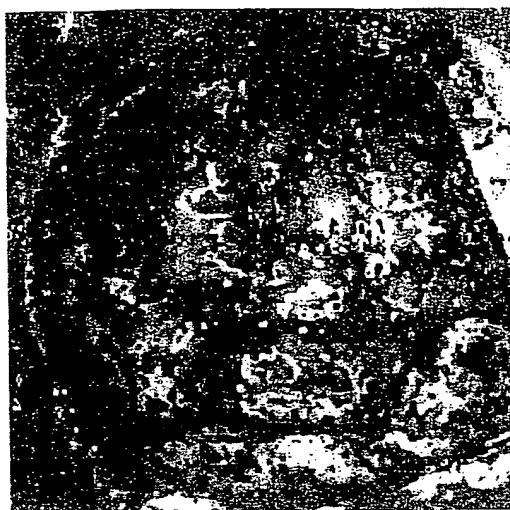

Fig. 41

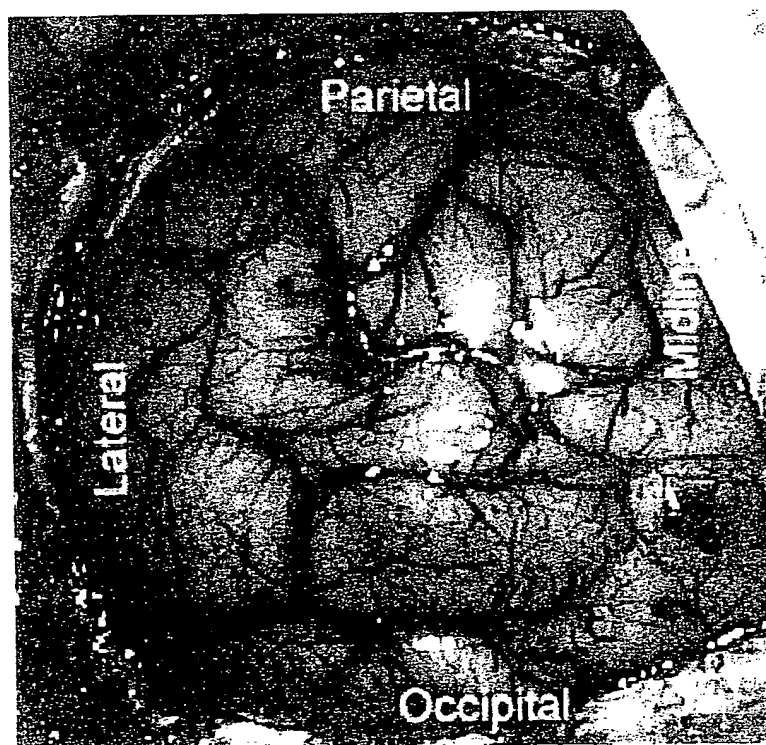

Fig. 42

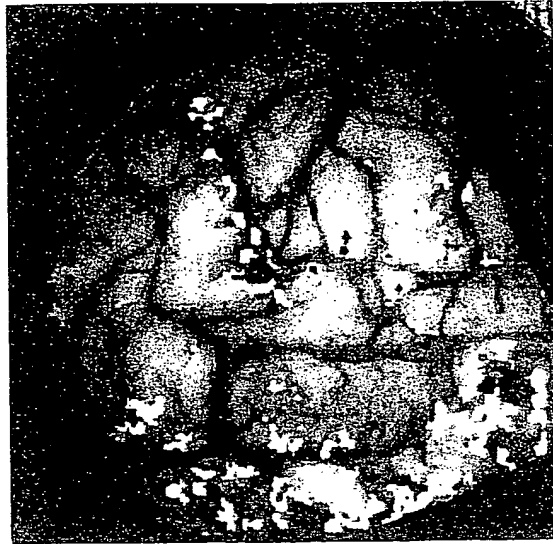

Fig. 43



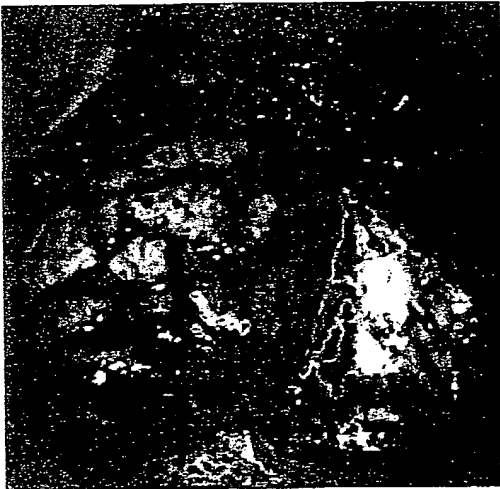

Fig. 44

Fig. 45

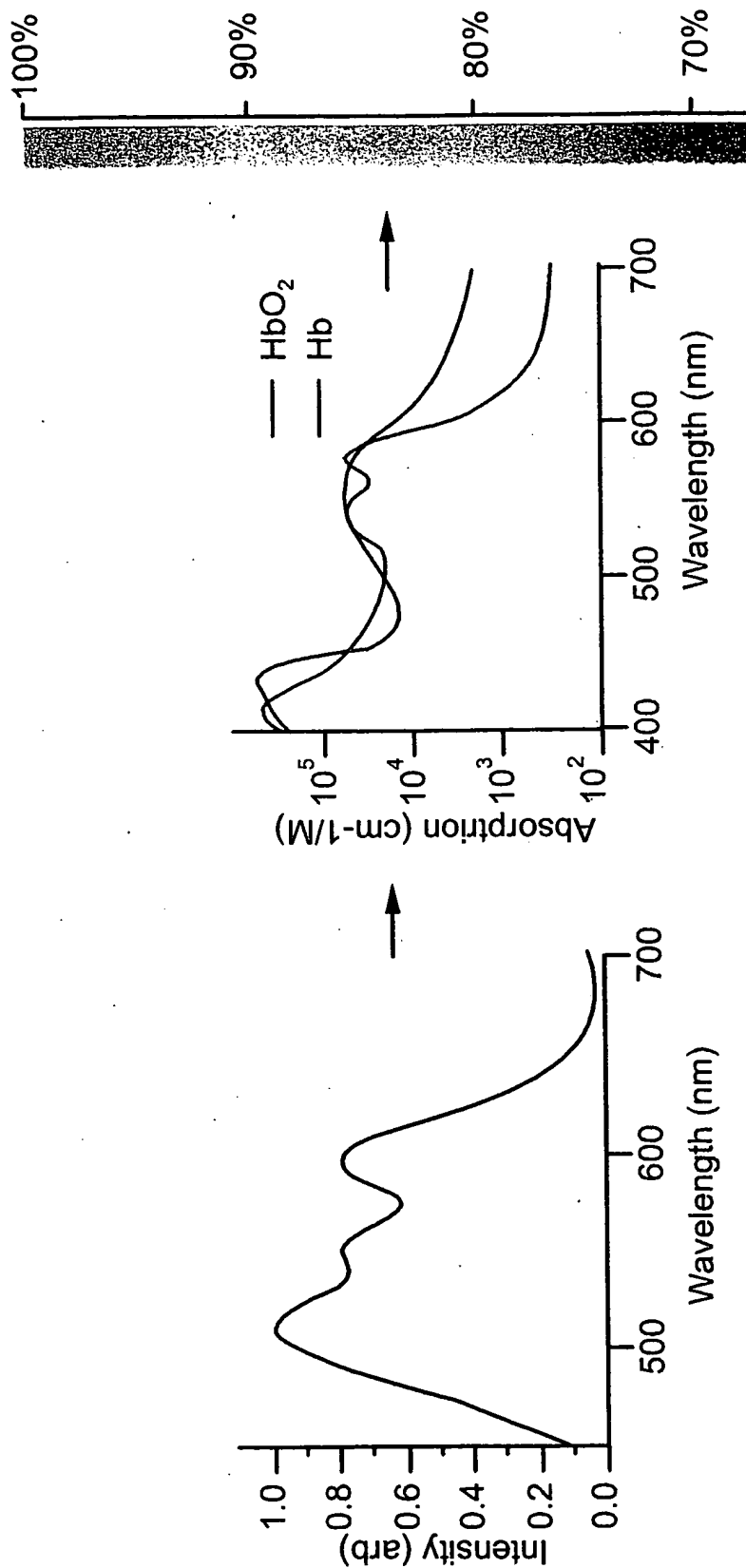

Fig. 46



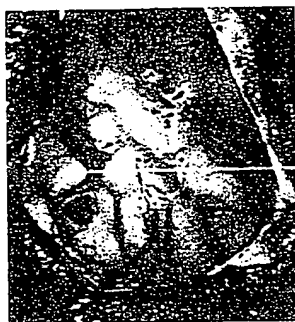

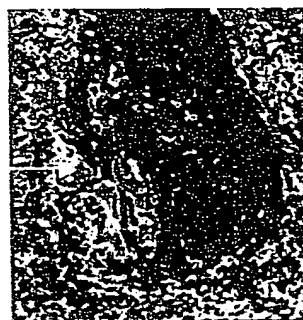

Fig. 47



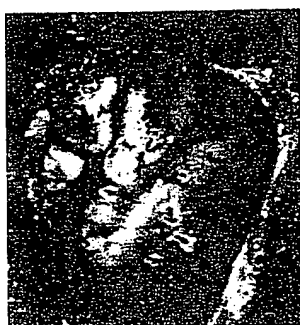

-



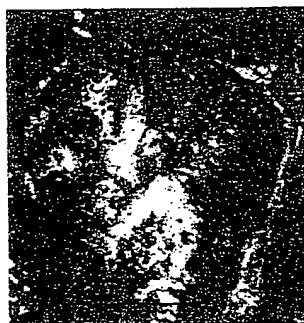

=



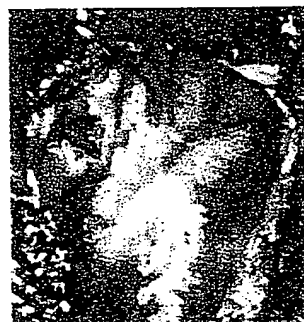

Fig. 48



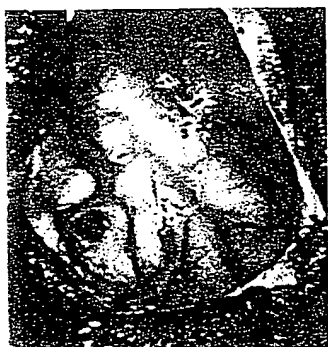

+



=



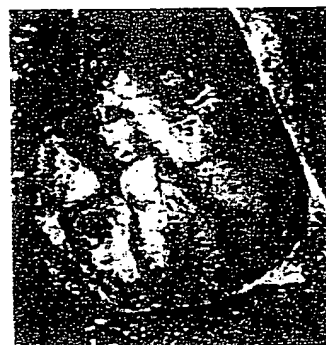

Fig. 49

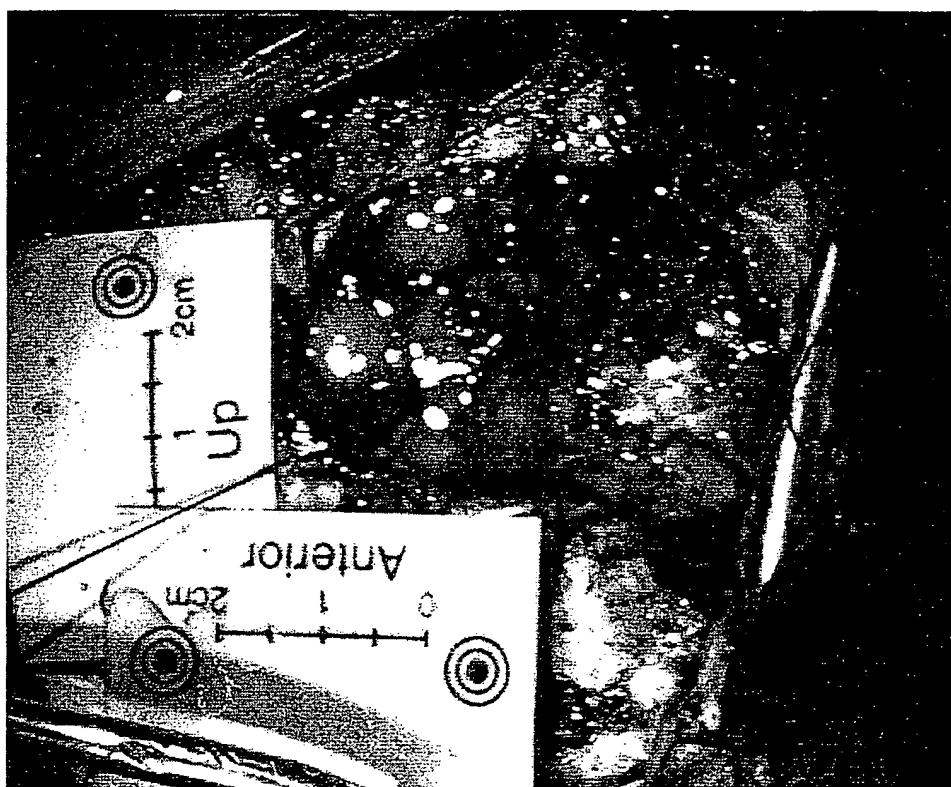

Fig. 50



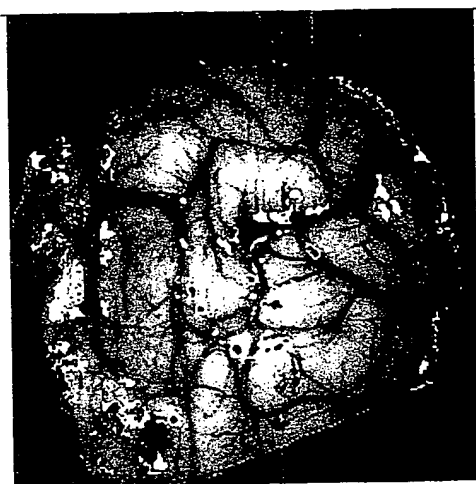

Fig. 51a



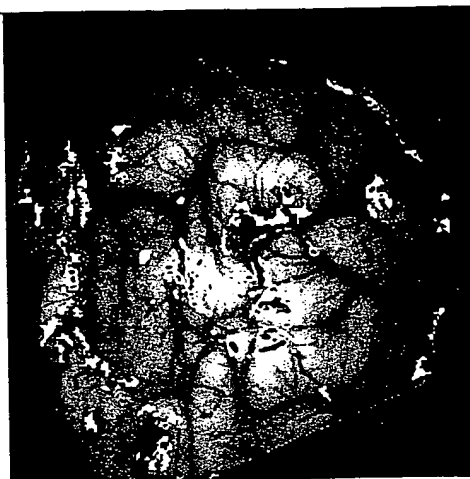

Fig. 51b



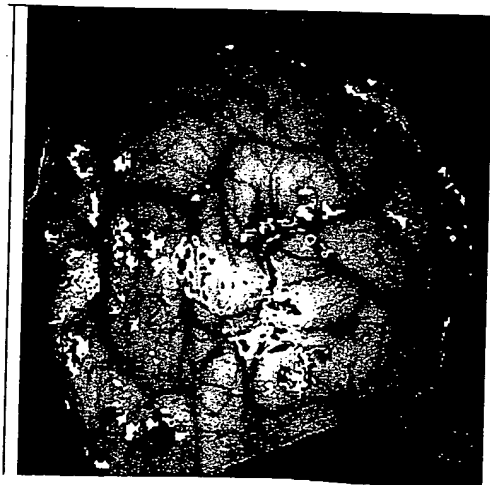

Fig. 51c



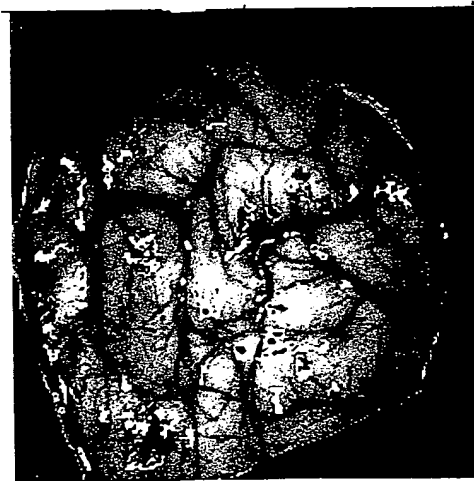

Fig. 51d

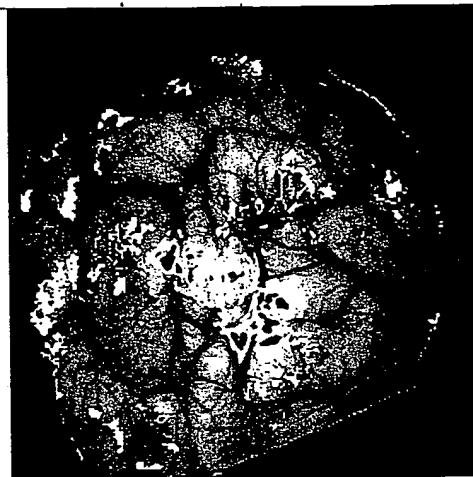

Fig. 51e

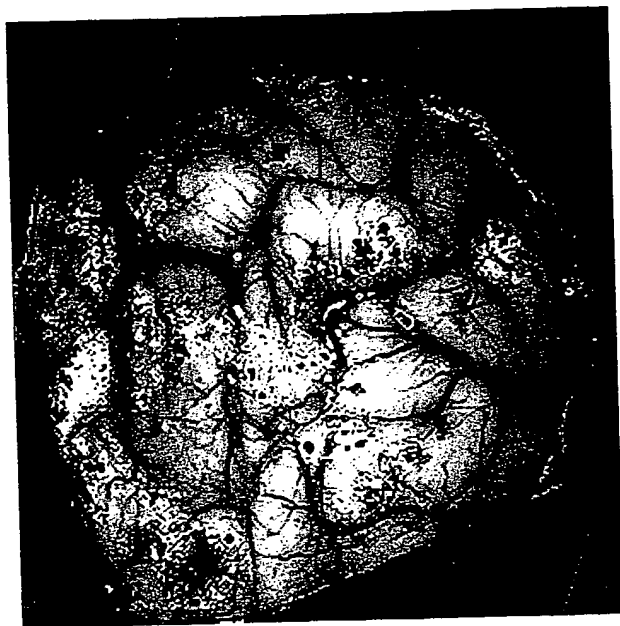

Fig. 52